

MRSA Pictures and Staph Infection Pictures



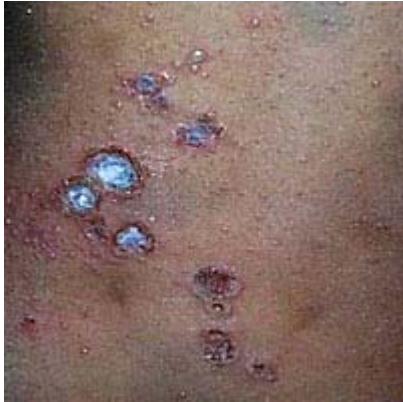

Staph infection on back



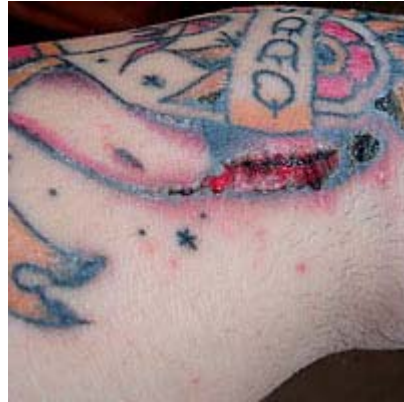

Staph infection on tattoo



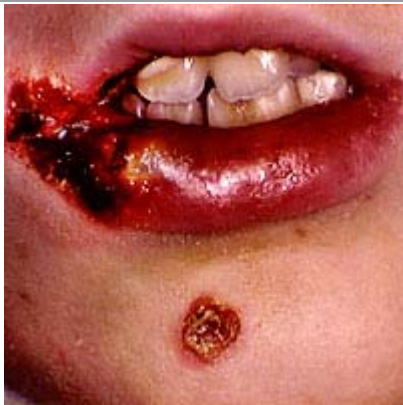

Staph impetigo



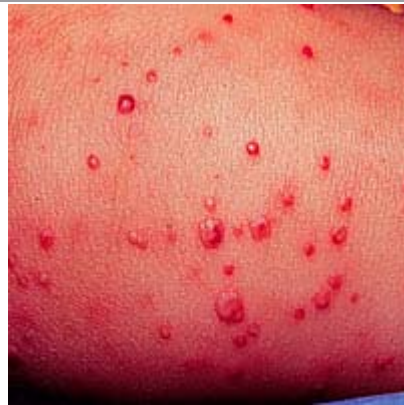

Staph infection



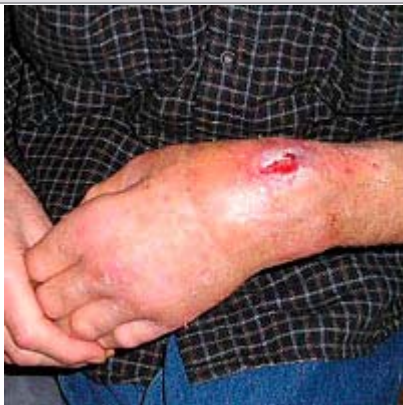

Staph infection on wrist



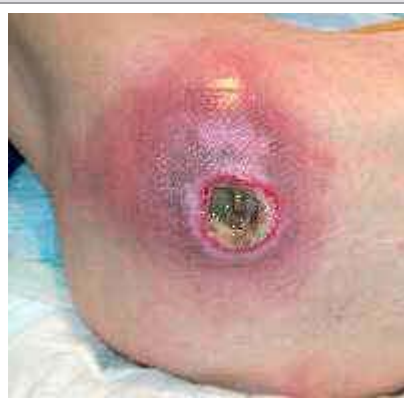

MRSA



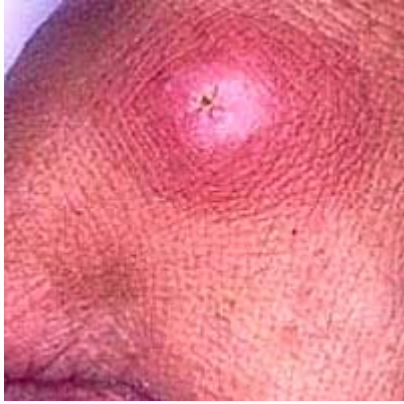

MRSA on hand



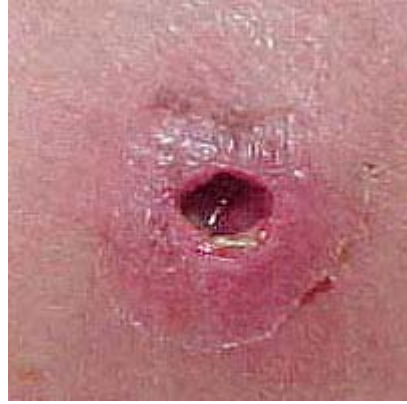

MRSA close up



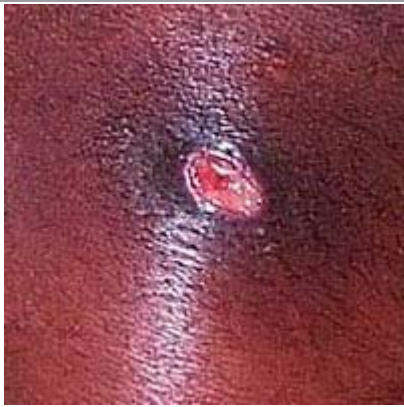

MRSA on knee



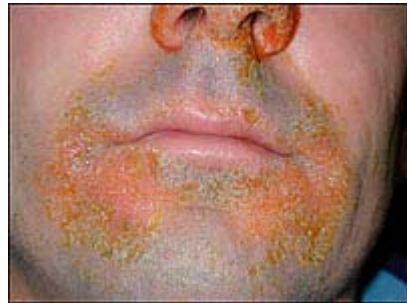

Impetigo on face



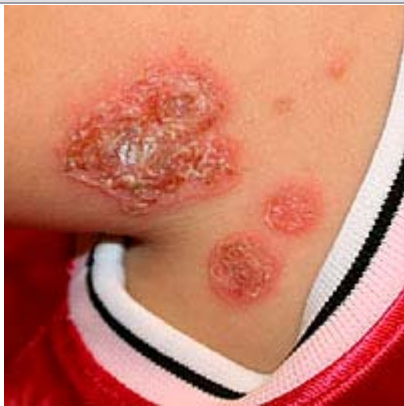

Impetigo



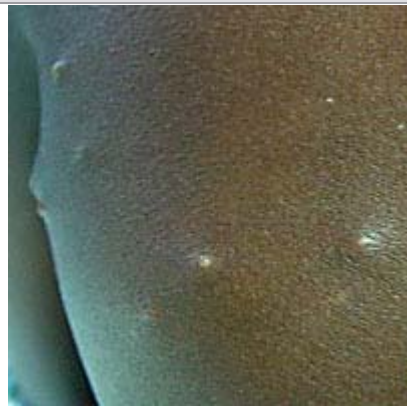

Furunculosis



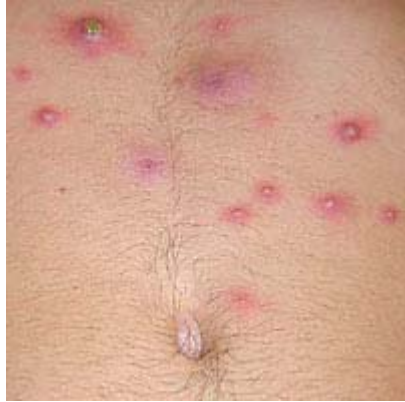

Furunculosis



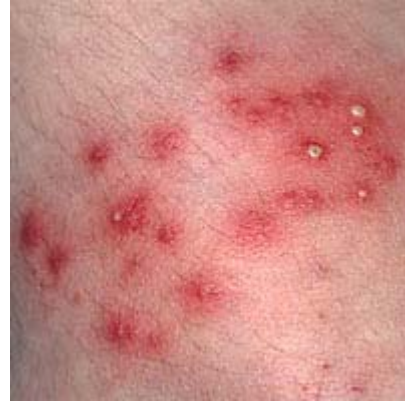

Folliculitis



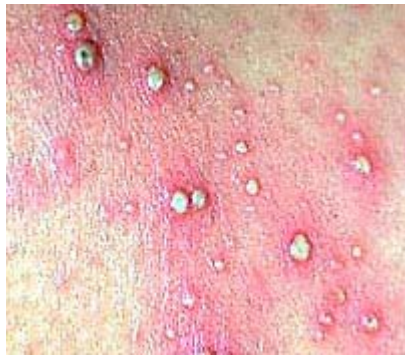

Folliculitis



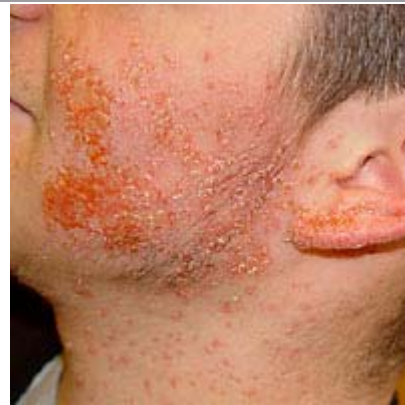

Contact Dermatitis



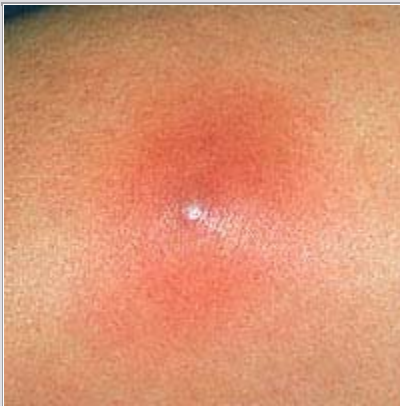

Cellulitis



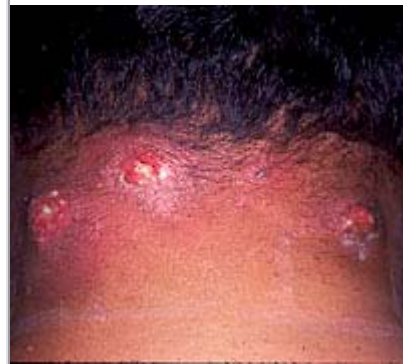

Carbuncle



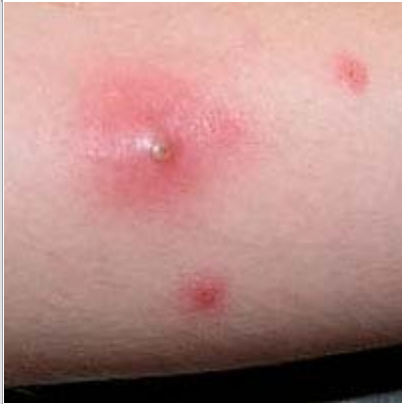

Boil



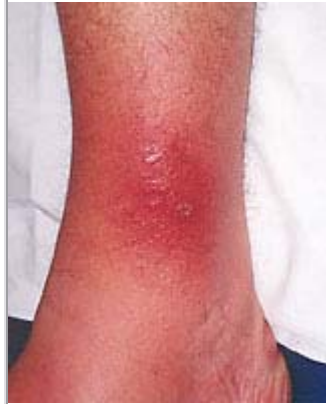

Cellulitis



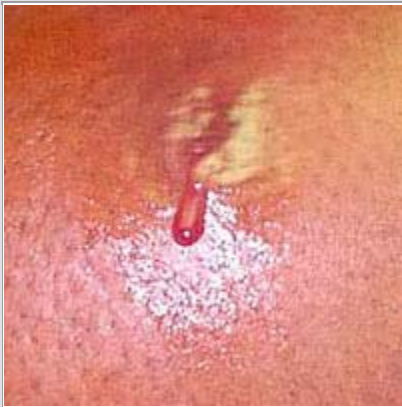

drainage



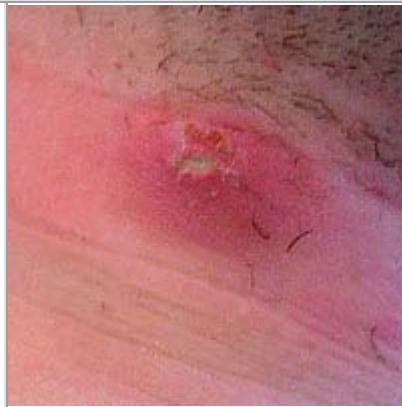

Neck infection



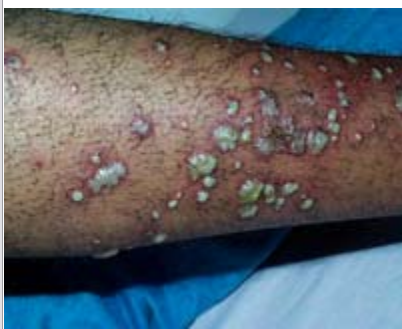

Arm infection



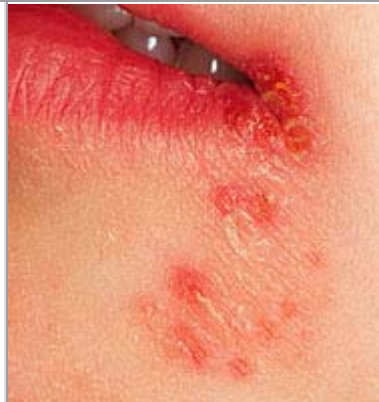

infection on face



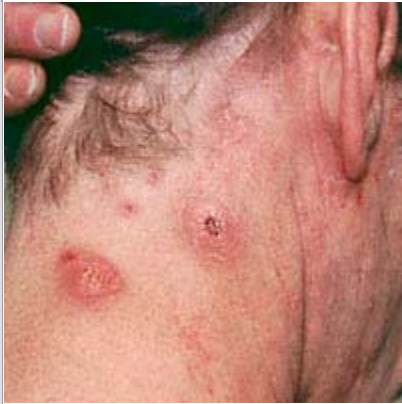

Infection on neck



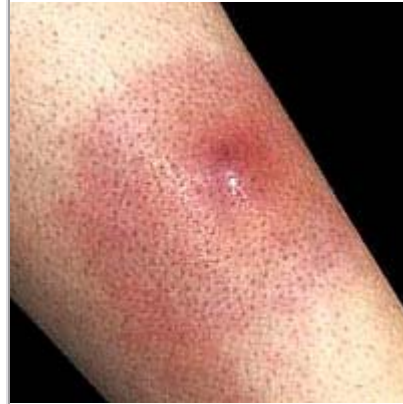

Skin infection